

Washington University School of Medicine

Digital Commons@Becker

---

Open Access Publications

---

5-1-2020

## Heterotopic pregnancy diagnosed with point-of-care ultrasound in the emergency department: A case report

Ian J Holley

*Washington University School of Medicine in St. Louis*

Sean P Stickles

*Washington University School of Medicine in St. Louis*

Follow this and additional works at: [https://digitalcommons.wustl.edu/open\\_access\\_pubs](https://digitalcommons.wustl.edu/open_access_pubs)

**Please let us know how this document benefits you.**

---

### Recommended Citation

Holley, Ian J and Stickles, Sean P, "Heterotopic pregnancy diagnosed with point-of-care ultrasound in the emergency department: A case report." *Clinical Practice and Cases in Emergency Medicine*. 4, 2. 178 - 180. (2020).

[https://digitalcommons.wustl.edu/open\\_access\\_pubs/9857](https://digitalcommons.wustl.edu/open_access_pubs/9857)

This Open Access Publication is brought to you for free and open access by Digital Commons@Becker. It has been accepted for inclusion in Open Access Publications by an authorized administrator of Digital Commons@Becker. For more information, please contact [vanam@wustl.edu](mailto:vanam@wustl.edu).

# UC Irvine

## Clinical Practice and Cases in Emergency Medicine

### Title

Heterotopic Pregnancy Diagnosed with Point-of-care Ultrasound in the Emergency Department: A Case Report

### Permalink

<https://escholarship.org/uc/item/4612b75k>

### Journal

Clinical Practice and Cases in Emergency Medicine, 4(2)

### ISSN

2474-252X

### Authors

Holley, Ian J.  
Stickles, Sean P.

### Publication Date

2020

### DOI

10.5811/cpcem.2020.2.45933

### Supplemental Material

<https://escholarship.org/uc/item/4612b75k#supplemental>

### License

<https://creativecommons.org/licenses/by/4.0/> 4.0

Peer reviewed

# Heterotopic Pregnancy Diagnosed with Point-of-care Ultrasound in the Emergency Department: A Case Report

Ian J. Holley, MD  
Sean P. Stickles, MD

Washington University School of Medicine in St. Louis, Department of Emergency Medicine, St. Louis, Missouri

Section Editor: Shadi Lahham, MD

Submission history: Submitted November 19, 2019; Revision received February 3, 2020; Accepted February 7, 2020

Electronically published April 23, 2020

Full text available through open access at [http://escholarship.org/uc/uciem\\_cpem](http://escholarship.org/uc/uciem_cpem)

DOI: 10.5811/cpem.2020.2.45933

**Introduction:** Heterotopic pregnancies are rare. However, they are occurring with increasing frequency. Unfortunately, diagnosis is frequently delayed, with patients presenting in extremis.

**Case Report:** We present a case of a heterotopic pregnancy diagnosed by point-of-care ultrasound (POCUS) in a woman presenting with lower abdominal pain, who had a documented normal first trimester ultrasound the day prior to presentation.

**Discussion:** Given the increasing rates of heterotopic pregnancies, we can no longer be reassured by the presence of an intra-uterine pregnancy (IUP) in a patient with concerning signs and symptoms of a ruptured ectopic pregnancy. A thorough POCUS evaluation of the uterus and adnexa is essential for the diagnosis of heterotopic pregnancy in the emergency department.

**Conclusion:** This case highlights the value POCUS brings to the emergency department evaluation of patients in early pregnancy. [Clin Pract Cases Emerg Med. 2020;4(2):178–180.]

**Keywords:** *Heterotopic pregnancy; Point-of-care ultrasound; POCUS; Emergency Medicine.*

---

## INTRODUCTION

A heterotopic pregnancy occurs when there is an intrauterine pregnancy (IUP) as well as an extrauterine, or ectopic, pregnancy. Traditionally, heterotopic pregnancies have been thought to be extremely rare. This was based on early theoretical calculations from 1948, which estimated the incidence of heterotopic pregnancy to be 1 in 30,000 pregnancies.<sup>1</sup> However, more recent data estimates rates as high as 1:100 – 1:8000,<sup>2-4</sup> with the highest rates occurring in patients undergoing assisted reproductive technologies (ART), such as in vitro fertilization, super ovulation, and intrauterine insemination.<sup>3</sup>

Unfortunately, owing to the diagnostic challenges, the majority of heterotopic cases present late, with patients presenting in hemorrhagic shock or with an acute abdomen after the ectopic pregnancy ruptures.<sup>5</sup> Many heterotopic pregnancies are missed on routine emergency department (ED) and obstetrics (OB) ultrasounds after visualization of an IUP.<sup>2-4,7</sup> In this report we present a case of a patient diagnosed with a ruptured heterotopic

pregnancy via point-of-care ultrasound (POCUS) in the ED following a documented normal IUP on routine OB ultrasound the preceding day.

## CASE REPORT

A 27-year-old female, gravida 3, para 1, at eight-weeks gestation and a remote history of treated cervicitis, presented to the ED with a two-day history of diffuse, crampy abdominal pain without vaginal bleeding or urinary symptoms. The patient had been seen in clinic the day prior to ED presentation where she underwent a transvaginal ultrasound and was documented to have a live IUP at eight-weeks gestation with normal uterus and adnexa, and a small amount of free fluid in the cul-de-sac.

In the ED she was tachycardic at 116 beats per minute and normotensive. Her abdomen was diffusely tender. A point-of-care transabdominal pelvic ultrasound was performed to evaluate the pregnancy, which noted a live IUP and left adnexal ectopic pregnancy (Image and Video) with free fluid noted in the pelvis

and Morison's pouch. OB was consulted and agreed with the diagnosis. The patient was taken emergently to the operating room and underwent a left salpingectomy, and 800 milliliters of intra-abdominal blood was evacuated. The patient was able to carry the IUP to term without further complications.

## DISCUSSION

Given the rarity of heterotopic pregnancies, the finding of an IUP on ultrasound may lead to false reassurance, resulting in missed extrauterine masses.<sup>1-5</sup> This may explain why a majority of heterotopic pregnancies are often missed on initial ultrasound imaging.<sup>2-4,6</sup> While the increased use of ART may attribute to the increased rates of ectopic pregnancies in recent years, up to one half of patients with ectopic pregnancies have no identifiable risk factors.<sup>2-4,6</sup>

Diagnosis of ectopic pregnancies can be difficult, and diagnosing heterotopic pregnancies are even more so. It is important that providers adopt a thorough evaluative process for women presenting with abdominal and pelvic pain in early pregnancy, with particular focus on physical exam and diagnostics, including POCUS. Physical exam findings in the setting of a ruptured extrauterine pregnancy include diffuse abdominal tenderness to light palpation or cough and cervical motion tenderness, with positive likelihood ratios of 4.2-4.5 and 4.9, respectively.<sup>7</sup>

Findings on ultrasound of an extrauterine pregnancy include the "blob" (extrauterine mixed echogenic mass) and "bagel" (extrauterine sac-like structure) signs in early pregnancy, fetus with measurable heart rate if presenting later,<sup>2,8</sup> and signs of rupture, including fluid in the pelvis and Morison's pouch. Ultrasound evaluations in early pregnancy should include evaluation in longitudinal and transverse planes throughout the uterus, as well as the adnexa. An initial evaluation using a transabdominal approach with a low-frequency curvilinear probe

is appropriate, but should be followed by a transvaginal approach with a high-frequency endocavitary probe when concerning, but non-diagnostic, findings are noted.

### CPC-EM Capsule

What do we already know about this clinical entity?

*Heterotopic pregnancies are occurring with increasing frequency, and when missed result in significant morbidity for the patient.*

What makes this presentation of disease reportable?

*We describe a heterotopic pregnancy diagnosed on emergency department point-of-care ultrasound one day after a documented normal outpatient obstetrics ultrasound.*

What is the major learning point?

*Pregnant patients with abdominal pain require complete ultrasound assessment of the uterus and adnexa. The presence of intrauterine pregnancy (IUP) does not rule out an ectopic.*

How might this improve emergency medicine practice?

*Early identification and management of heterotopic pregnancy can provide improved outcomes for both the mother and the IUP.*



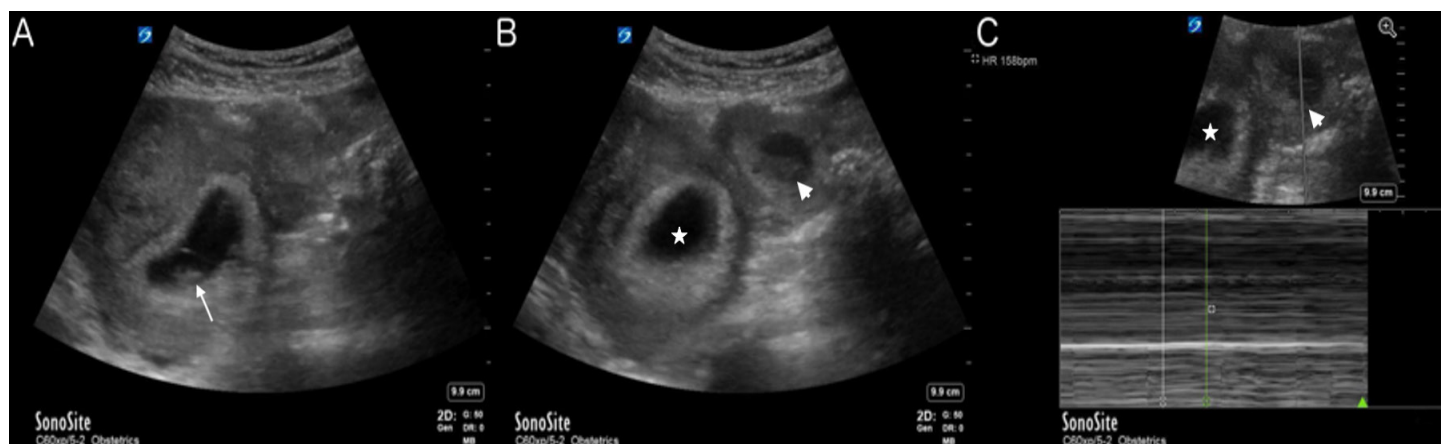

**Image.** A) Visualized intrauterine pregnancy (arrow); B) Uterus (star) with ectopic pregnancy (arrowhead) seen in the left adnexa; C) Uterus (star) with M-mode through the ectopic pregnancy (arrowhead) demonstrating a fetal heart rate of 158 beats per minute.

Once the heterotopic pregnancy is diagnosed, treatment is surgical. Unlike in ectopic pregnancy, there is no role for methotrexate given the concomitant IUP.<sup>9</sup> The surgical approach varies based on location of the ectopic, most commonly a laparoscopic approach if stable or laparotomy if unstable.<sup>9</sup> As with other early-pregnancy bleeding or ectopic rupture, Rhesus negative mothers should be given Rho(D) immune globulin.

## CONCLUSION

Heterotopic pregnancy can present a diagnostic challenge in the OB clinic and ED. The increased frequency of heterotopic pregnancy, due to increased use of ART for hopeful mothers, makes it imperative that the era of “an IUP rules out an ectopic” come to an abrupt end. Providers caring for pregnant women should adopt a thorough, formalized evaluative process and consider heterotopic pregnancy in all pregnant women, particularly in those with risk factors, significant symptoms, or concerning ultrasound findings, despite the presence of an IUP.

**Video.** A transabdominal pelvic ultrasound demonstrating an intrauterine pregnancy (IUP) and a left adnexal mass. M-mode, which is used to determine fetal heart rate, demonstrates heart rates for the IUP and left adnexal mass of 156 beats per minute (bpm) and 158 bpm, respectively. Free fluid is visible in the right upper quadrant in Morrison's pouch.

Documented patient informed consent has been obtained and filed for publication of this case report.

## REFERENCES

1. DeVoe RW and Pratt J. Simultaneous intrauterine and extrauterine pregnancy. *Am J Obstet Gynecol* 1948;56(6):1119-26.

*Address for Correspondence:* Ian Holley, MD, Washington University School of Medicine in St. Louis, Department of Emergency Medicine, 660 S. Euclid Ave., Campus Box 8072, St. Louis, MO 63110. Email: ianholley@wustl.edu.

*Conflicts of Interest:* By the CPC-EM article submission agreement, all authors are required to disclose all affiliations, funding sources and financial or management relationships that could be perceived as potential sources of bias. The authors disclosed none.

*Copyright:* © 2020 Holley et al. This is an open access article distributed in accordance with the terms of the Creative Commons Attribution (CC BY 4.0) License. See: <http://creativecommons.org/licenses/by/4.0/>

2. Kwok TC and Morgan G. Think Heterotopic: A Case Report of Heterotopic Pregnancy Detected on Thorough Ultrasonography. *J Medical Cases*. 2012;3(5):326-8.
3. Breyer MJ and Costantino TG. Heterotopic gestation: another possibility for the emergency bedside ultrasonographer to consider. *J Emerg Med*. 2004;26(1):81-4.
4. Avitabile NC, Kaban NL, Siadecki SD, et al. Two cases of heterotopic pregnancy: review of the literature and sonographic diagnosis in the emergency department. *J Ultrasound Med*. 2015;34(3):527-30.
5. Press GM and Martinez A. Heterotopic pregnancy diagnosed by emergency ultrasound. *J Emerg Med*. 2007;33(1):25-7.
6. Mihmanli V, Kilickaya A, Cetinkaya N, et al. Spontaneous Heterotopic Pregnancy Presenting with Hemoperitoneum. *J Emerg Med*. 2016;50(1):44-6.
7. Crochet JR, Bastian LA, Chireau MV. Does this woman have an ectopic pregnancy? the rational clinical examination systematic review. *JAMA*. 2013;309(16):1722-9.
8. Wang PS, Rodgers SK, Horrow MM. Ultrasound of the First Trimester. *Radiol Clin North Am*. 2019;57(3):617-33.
9. Louis-Sylvestre C, Morice P, Chapron C, et al. The role of laparoscopy in the diagnosis and management of heterotopic pregnancies. *Hum Reprod*. 1997;12(5):1100-2.